

Figure 4

*T. hoffmani* in gill section of a fingerling Chinook salmon. Note hyperplastic lamellar epithelium (arrow).

M-G G stain. X200.

Figure 5

*T. hoffmani* (arrow). Higher magnification of Fig. 4. Note hypertrophy and hyperplasia of the lamellar epithelium.

M-G G stain. X500.

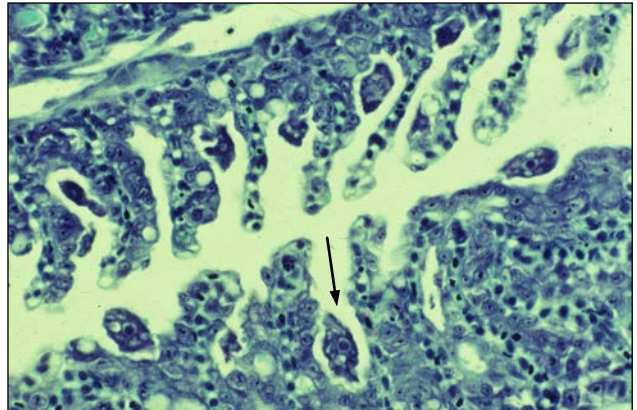

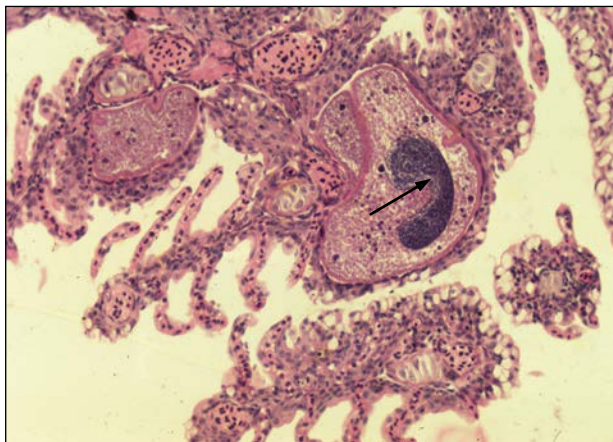

Figure 6

*Icthyophthirius multifiliis* in the gill of a fingerling rainbow trout. Note the characteristic horseshoe-shaped nucleus (arrow).

H&E stain. X250.